

References for BOFAS 2023 Imaging Talk

Karan MALHOTRA

Progressive Collapsing Foot Deformity

1. Kim J, Rajan L, Fuller R, Sofka C, Cororaton A, Demetracopoulos C, Ellis S, Deland J. Radiographic Cutoff Values for Predicting Lateral Bony Impingement in Progressive Collapsing Foot Deformity. **Foot Ankle Int.** 2022 Sep;43(9):1219-1226. doi: 10.1177/10711007221099010. PMID: [35699393](#)
2. Chan JY, Greenfield ST, Soukup DS, Do HT, Deland JT, Ellis SJ. Contribution of Lateral Column Lengthening to Correction of Forefoot Abduction in Stage IIb Adult Acquired Flatfoot Deformity Reconstruction. **Foot Ankle Int.** 2015 Dec;36(12):1400-11. doi: 10.1177/1071100715596607. PMID: [26216884](#)

Medial Clear Space

3. Arthur D, Pyle C, Shymon SJ, Lee D, Harris T. Correlating Arthroscopic and Radiographic Findings of Deep Deltoid Ligament Injuries in Rotational Ankle Fractures. **Foot Ankle Int.** 2021 Mar;42(3):251-256. doi: 10.1177/1071100720962796. PMID: [33106030](#)
4. Yousaf S, Saleh A, Ahluwalia A, Haleem S, Hayat Z, Ramesh P. Systematic Review of Stress Radiographic Modalities Stability Assessment in Supination External Rotation Ankle Fractures. **Foot Ankle Orthop.** 2019 Dec 20;4(4):2473011419890861. doi: 10.1177/2473011419890861. PMID: [35097353](#)

CT & Fibular Mal-reduction

5. Prior CP, Widnall JC, Rehman AK, Weller DM, Wood EV. A simplified, validated protocol for measuring fibular reduction on ankle CT. **Foot Ankle Surg.** 2017 Mar;23(1):53-56. doi: 10.1016/j.fas.2016.02.005. PMID: [28159044](#)
6. Thordarson DB, Motamed S, Hedman T, Ebramzadeh E, Bakshian S. The effect of fibular malreduction on contact pressures in an ankle fracture malunion model. **J Bone Joint Surg Am.** 1997 Dec;79(12):1809-15. doi: 10.2106/00004623-199712000-00006. PMID: [9409794](#)

CT & Syndesmosis

7. Abdelaziz ME, Hagemeyer N, Guss D, El-Hawary A, El-Mowafi H, DiGiovanni CW. Evaluation of Syndesmosis Reduction on CT scan. **Foot Ankle Int.** 2019 Sep;40(9):1087-1093. doi: 10.1177/1071100719849850. PMID: [31161809](#)
8. Patel S, Malhotra K, Cullen NP, Singh D, Goldberg AJ, Welck MJ. Defining reference values for the normal tibiofibular syndesmosis in adults using weight-bearing CT. **Bone Joint J.** 2019 Mar;101-B(3):348-352. doi: 10.1302/0301-620X.101B3.BJJ-2018-0829.R1. PMID: [30813789](#)

Fluoroscopic Tests for Syndesmosis Rupture

9. Pepe M, Kocadal O, Gunes Z, Calisal E, Ceritoglu K, Aktekin CN. A Radiographic Dye Method for Intraoperative Evaluation of Syndesmotic Injuries. **Foot Ankle Int.** 2017 Dec;38(12):1380-1386. doi: 10.1177/1071100717730328. PMID: [28901782](#)

Is the fibula reduced? Fluoroscopic assessment

10. Cogan C, Liu T, Toogood P. An Assessment of Normal Tibiofibular Anatomy on Lateral Fluoroscopy. **Foot Ankle Int.** 2020 Jul;41(7):866-869. doi: 10.1177/1071100720917639. PMID: [32418447](#)

MRI for ATFL Assessment

11. Li H, Hua Y, Feng S, Li H, Chen S. Lower Signal Intensity of the Anterior Talofibular Ligament is Associated with a Higher Rate of Return to Sport After ATFL Repair for Chronic Lateral Ankle Instability. **Am J Sports Med.** 2019 Aug;47(10):2380-2385. doi: 10.1177/0363546519858588. PMID: [31246495](#)

MRI for Tendons

12. Aydın H, Kızılgöz V, Ersan Ö, Hekimoğlu B. The Role of Diffusion Weighted MR Imaging in the Diagnosis of Tendon Injuries of the Ankle and Foot. **Medicina (Kaunas).** 2022 Feb 20;58(2):321. doi: 10.3390/medicina58020321. PMID: [35208644](#)

SPECT CT for Infection

13. Serino J, Kunze KN, Jacobsen SK, Morash JG, Holmes GB Jr, Lin J, Lee S, Hamid KS, Bohl DD. Nuclear Medicine for the Orthopedic Foot and Ankle Surgeon. **Foot Ankle Int.** 2020 May;41(5):612-623. doi: 10.1177/1071100720910422. PMID: [32141327](#)
14. Yoo IR. Bone SPECT/CT of the Foot and Ankle: Potential Clinical Application for Chronic Foot Pain. **Nucl Med Mol Imaging.** 2020 Feb;54(1):1-8. doi: 10.1007/s13139-019-00627-5. PMID: [32206126](#)

SPECT for the unknown

15. Eelsing R, Hemke R, Schepers T. The added value of SPECT/CT in the painful foot and ankle: A review of the literature. **Foot Ankle Surg.** 2021 Oct;27(7):715-722. doi: 10.1016/j.fas.2020.09.009. PMID: [33046381](#)
16. Claassen L, Yao D, Ettinger S, Lerch M, Daniilidis K, Stukenborg-Colsman C, Plaass C. Relevance of SPECT-CT in Complex Cases of Foot and Ankle Surgery: A Comparison With MRI. **Foot Ankle Spec.** 2020 Dec;13(6):451-462. doi: 10.1177/1938640019890987. PMID: [31808360](#)
17. Ghani Y, Najefi AA, Bernasconi A, Welck M, Cullen N, Patel S. The Value of SPECT-CT in Diagnosing Complex Non-Arthritic and Non-Neoplastic Conditions of the Foot and Ankle. **Foot Ankle Spec.** 2021 Dec 7:19386400211062458. doi: 10.1177/19386400211062458. PMID: [34872382](#)

Weightbearing CT

18. Lintz F, Welck M, Bernasconi A, Thornton J, Cullen NP, Singh D, Goldberg A. 3D Biometrics for Hindfoot Alignment Using Weightbearing CT. **Foot Ankle Int.** 2017 Jun;38(6):684-689. doi: 10.1177/1071100717690806. PMID: [28183212](#)
19. Lintz F, de Cesar Netto C. Is Advanced Imaging a Must in the Assessment of Progressive Collapsing Foot Deformity? **Foot Ankle Clin.** 2021 Sep;26(3):427-442. doi: 10.1016/j.fcl.2021.05.001. PMID: [34332728](#)
20. Richter M, de Cesar Netto C, Lintz F, Barg A, Burssens A, Ellis S. The Assessment of Ankle Osteoarthritis with Weight-Bearing Computed Tomography. **Foot Ankle Clin.** 2022 Mar;27(1):13-36. doi: 10.1016/j.fcl.2021.11.001. PMID: [35219362](#)



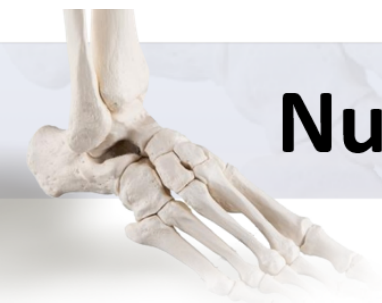

Nuclear Medicine Algorithm

